



International Journal of
**Zoological
Research**

ISSN 1811-9778



Academic
Journals Inc.

www.academicjournals.com



Research Article

Efficacy of Seaweed (*Sargassum* sp.) Extract to Prevent Vibriosis in White Shrimp (*Litopenaeus vannamei*) Juvenile

Mulyadi, Indriyani Nur and Wa Iba

Department of Aquaculture, Faculty of Fisheries and Marine Science, Halu Oleo University, 93232 Kendari, JL. HEA Mokodompit, Anduonohu, South East Sulawesi, Indonesia

Abstract

Background and Objectives: Marine algae, especially brown algae (*Sargassum* sp.), is a natural compound plant capable of being prophylactic and immunostimulant. This study was aimed to evaluate the efficacy of seaweed (*Sargassum* sp.) extract to improve resistance and immune response of juvenile white shrimps (*Litopenaeus vannamei*) infected by *Vibrio alginolyticus*.

Materials and Methods: The ethanolic extract of seaweed was used to evaluate its antibacterial effect by immerse the juvenile shrimp at a dose level of 0 (control), 150, 250 and 350 ppm for 3 h. Shrimp immune response was observed based on total haemocyte count (THC) and differential haemocyte count (DHC). Moreover, the bacterial challenge test was used for the evaluation of shrimp resistance.

Results: The immersed shrimp in 150 ppm extract showed a significant increase in the number of THC and improve DHC value. During bacterial challenge test, shrimp juveniles immersed in 150 and 250 ppm had a 100% relative percent survival (RPS) which was higher than those in 350 ppm that had only 50% survival. Moreover, there were no significant histological changes of the hepatopancreas organ following infection in shrimps immersed in 150 and 250 ppm seaweed extract groups, whereas shrimps in control group showed hyperplasia and necrotic in nucleus cells. In addition, changes in the form of excess fat infiltration occurred in tissues indicates the vulnerability of shrimp in control group. **Conclusion:** The study indicates that extract of brown seaweed *Sargassum* sp. is a potential immunostimulant to be used in juvenile white shrimps culture to control vibriosis.

Key words: Antibacterial, immunostimulant, white leg shrimp, *Sargassum* sp., survival, hemolymph

Citation: Mulyadi, Indriyani Nur and Wa Iba, 2020. Efficacy of seaweed (*Sargassum* sp.) extract to prevent vibriosis in white shrimp (*Litopenaeus vannamei*) juvenile. Int. J. Zool. Res., 16: 1-11.

Corresponding Author: Indriyani Nur, Department of Aquaculture, Faculty of Fisheries and Marine Science, Halu Oleo University, 93232 Kendari, JL. HEA Mokodompit, Anduonohu, South East Sulawesi, Indonesia

Copyright: © 2020 Mulyadi *et al.* This is an open access article distributed under the terms of the creative commons attribution License, which permits unrestricted use, distribution and reproduction in any medium, provided the original author and source are credited.

Competing Interest: The authors have declared that no competing interest exists.

Data Availability: All relevant data are within the paper and its supporting information files.

INTRODUCTION

White leg shrimp (*Litopenaeus vannamei*) is one of the world largest cultivated shrimp species^{1,2}. Over the next few years, the increasing demand for white shrimps compelled intensive cultivation of this species, causing many issues due to increased disease outbreaks induced by microorganisms resulting in mass mortality³. Disease in white leg shrimp larvae and early juveniles caused by bacteria is an adverse problem in hatchery or nursery phase and will imminently affect its culture sustainability and productivity^{4,5}.

The high mortality of larvae and early juveniles in shrimp hatchery as a result of vibrio bacterial strains infection or known as vibriosis disease is caused by bacteria *V. harveyi*, *V. parahaemolyticus* and *V. alginolyticus*⁵⁻⁸. While most of bacterial species were less pathogenic in nature, it has been recorded that vibrio bacterial diseases in penaeid shrimp cultivation systems involving at least 14 species, include *Vibrio harveyi*, *V. splendidus*, *V. parahaemolyticus*, *V. alginolyticus*, *V. anguillarum*, *V. vulnificus*, *V. campbelli*, *V. fischeri*, *V. damsella*, *V. pelagicus*, *V. orientalis*, *V. ordalii*, *V. mediterrani* and *V. logei*⁹. Some control measures that may overcome such diseases including supervision of water quality, proper feeding and dosing appropriate immunostimulants.

Pathogen control is essential to prevent vibriosis outbreak in shrimp hatchery and nursery phase. Generally, the common practices in vibrio bacterial control is the application of synthetic chemicals such as antibiotics and drugs compounds during hatchery phase of the shrimp. However, owing to technical, operational, ecological and financial variables and constraints, this was not a very effective approach. In the last few years, the use of many forms of synthetic chemicals in the pathogen control program has been restricted. It is partly due to high cost of synthetic antibiotics, concern about negative effects over the environment, harmful effects on human health and other non-target populations, their non-biodegradable nature, high rate of ecosystem biological magnification and increasing antibiotic resistance¹⁰. This indiscriminate and unabated use of chemicals and antibiotics, however, has resulted an intense discussion among environmentalist and government agencies to prohibit these products completely. These factors put forward for the growth of a broad range of shrimp aquaculture sustainability approaches. Thus, the concept of pathogen disease control in aquaculture, particularly using herbal and phytopharmaca for disease prevention has received wide spread attention during the last decade^{11,12}.

Similar to their terrestrial counterpart, marine plants (seaweeds or macroalgae) are also regarded as a wealthy source of bioactive molecules^{13,14}. Some seaweed species were recognized and extracted for a broad range of bioactive compounds with various pharmacological functions, including antioxidants, soluble nutritional fibres, proteins, minerals, vitamins, phytochemicals and polyunsaturated fatty acids¹⁵. Marine algae, particularly brown algae (*Sargassum* sp.), is a natural compound factory that has the capacity as a prophylactic and immunostimulant material. The active ingredients in *Sargassum* sp. were described in our previous study including tannin, saponin, β -carotene, flavonoids, alkaloids, phenolic, steroid and glycoside¹⁶. Alginic acid¹⁷ and fucoidan¹⁸ from brown algae and K-carrageenan from red algae¹⁹ showed a role as an immune trigger which helps aquatic animals in preventing various diseases²⁰. Provision of natural immunity triggers proven to be able to optimize the health profile of aquatic animals including various immunity parameters such as total hemocyte count (THC) and phagocytic activity^{21,22}.

The research conducted by Yeh *et al.*²² showed that administration of *S. duplicatum* extract on white leg shrimp juvenile could strengthen its immunity during challenge test with pathogenic bacteria. The increase in immunity was due to the polysaccharides extract containing immunostimulants, specifically fucoidan and alginic acid. The intake of bioactive materials also reduces the vulnerability of aquatic animals to various types of diseases such as vibriosis and viral diseases such as white syndrome viruses¹⁸.

Application of immunostimulants to mitigate vibriosis infections in white shrimps juveniles needs to take into account the appropriate dosages and administration time. Yeh *et al.*²² and Huynh *et al.*²³ found that the control of *Vibrio* sp. in a hatchery with the use of *Sargassum* sp. extract from Penghu Island, Taiwan, by soaking shrimp larvae for 3 h at a dose of 300 ppm, was able to enhance the immunity of white leg shrimp larvae whereas higher doses did not affect the immune parameters. The study implied that the use of high doses may affect the shrimp immunity and less economical. Therefore, in this study lower dosage of *Sargassum* sp. extract from Buton Straits, Indonesia was used to determine its efficacy as immunostimulant in white shrimp juveniles.

MATERIALS AND METHODS

Preparation of seaweed extract: Samples of seaweed *Sargassum* sp. were collected from Bonerita waters, Buton Strait of South East Sulawesi Province between April and May,

2018. Seaweed were air dried at room temperature without sunlight exposure. Samples were subsequently chopped and ground using food grade blender into powder form and stored in a cool and dry place before further processing. The dried and ground seaweed was extracted using ethanol solution (1:4, w/v). After the maceration process with ethanol for 24 h, the extract was filtered and dried. Then, the extract was filtered using filter paper and the solvent evaporated to dryness under reduced pressure at 35°C using a rotary vacuum²⁴. The dried and powdered crude extracts were kept at 4°C and protected from light and moisture until further use.

Experimental shrimp and rearing activity: Juvenile white shrimps were acquired from the hatchery of Benur Kita, Barru, South Sulawesi, Indonesia and was raised at shrimp hatchery in Mata, Kendari, SE-Sulawesi, Indonesia until they reached juvenile size of 4-5 cm. Shrimps from the hatchery were reared for 2 weeks for acclimatization purpose to experiment condition. They fed 5 times a day (every 4 h) using *Artemia salina* and artificial commercial feed combination at 5% of the shrimp body weight. Furthermore, experimental shrimps were randomly distributed into 12 aquariums (40×25×30 cm) with density of 15 shrimps/aquarium, referring to the optimal density in intensive ponds between²⁵ 100-300 shrimps m⁻². Continuous aeration, siphoned and saline water renewal were applied to maintain clean and dissolved oxygen. During the experiment, water quality parameters were maintained on a normal level (temperature range was 28-30°C, DO>3 ppm and salinity was 33-35 ppt).

Experimental design: The experimental design of the present study was a complete randomized consisting of 3 treatments in triplicates. *Sargassum* extract was added to the water at levels of 0.0 (control), 150, 250 and 350 ppm. Juvenile shrimps were immersed for 3 h in aquarium with seaweed extract addition, then the shrimps were returned to normal water medium (Fig. 1).

Challenge test: After the 3 h immersion trial, the shrimps were challenged with *V. alginolyticus*. Infection was performed via an intramuscular injection of *V. alginolyticus* at a concentration of 10⁷ CFU mL⁻¹ using a 1 mL syringe and negative control 0.1 mL/individual shrimps were injected with Phosphate Buffered Saline. The clinical symptoms and mortality rates of the shrimps were observed for 72 h after injection.

Observed parameters: The experimental parameters observed were immune response, relative percent survival (RPS), hemolymph glucose, histopathology and clinical signs. The immune response parameters measured at 72 h post challenge test included total hemocyte count (THC) and differential hemocyte count (DHC). The THC was calculated to discover the number of the shrimp's hemocyte in reference to the method of Blaxhall and Daisley²⁶, whereas, DHC calculation was based on Martin and Graves²⁷.

Relative percent survival (RPS) versus control was calculated at the end of 72 h of infection using the formula by Amend²⁸:

$$RPS (\%) = 1 - \frac{\text{Number of shrimp mortality at the treatment group}}{\text{Number of shrimp mortality at the control group}} \times 100$$

Clinical signs were observed following 6 h of challenge test. The level of glucose in the hemolymph was measured by applying a drop of hemolymph to a chemically treated, disposable 'test-strip', which was then inserted into an electronic blood glucose meter. The reaction between the test strip and the hemolymph is detected by the glucose meter and presented in mg dL⁻¹ units²⁹.

Following the challenge test, histological examination was done through microscopic identification of the tissues. Hepatopancreas were removed from each shrimp with clinical indications. Tissues were cut into tiny parts and fixed in 10% formaldehyde. Fixed tissues then were processed for histological preparation (following procedures of

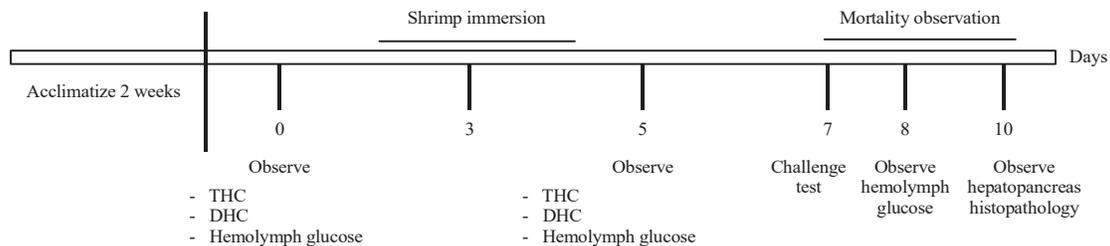

Fig. 1: Experimental design of the study

Takashima and Hibiya³⁰ and Munford *et al.*³¹. Dehydration was used to remove water from the tissues with a series of alcohols: 70-95-100% and then followed by clearing with xylene. Finally, the embedding agent was infiltrated the tissue. Embedding process was performed by placing tissue in fresh paraffin wax and allowing paraffin to cool, then they were cut into sections that can be put on a slide. Slides were stained with haematoxylin and eosin (H and E). Prepared sections and stained were examined under a light microscope (Olympus BX53), photograph was taken (Olympus DP21 camera with Stream program) and histopathological changes were assessed.

Statistical analysis: The immune parameters obtained and RPS data were analyzed using the analysis of variance (ANOVA). Duncan's test was used to determine significant differences ($p < 0.05$) using SPSS Statistics 20.0 software. Histopathological cause of bacterial infection was descriptively analyzed.

RESULTS

Hemolymph parameters: The levels of immune response were measured after 5 days of immersion treatment through recording total hemocyte count (THC) and differential hemocyte count (DHC). The highest number of THC was found in blood of shrimp juvenile immersed in 150 ppm of seaweed extract whereas, the lowest THC was in 350 ppm. It is suggested that the higher the concentration, the smaller the THC value (Fig. 2).

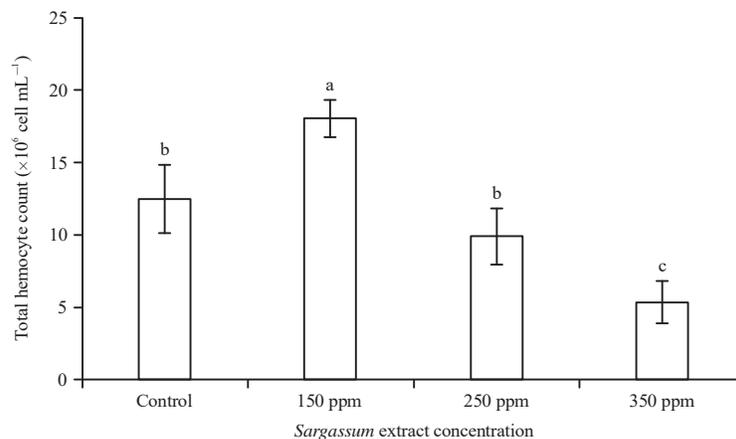

Fig. 2: THC of white leg shrimp juveniles after immersed in seaweed extract at different concentration (Mean \pm SE)
Different superscript letters indicated a significant difference among treatments ($p < 0.05$)

Observation on DHC directed at defining patterns of change of hyalin cells, semi-granular cells and granular cells proportion in hemolymph after extract *Sargassum* treatment. The H cells were the smallest cells with few granules, their nucleus occupied most of the space in cells. G cells were the biggest cells and contained abundant granules, while SG cells were smaller and contained less granules than G cells and were more round in common. Hyalin and semi-granular cells were the two dominant types of cells that demonstrate no distinctions in each treatments, whereas, semi-granular cells reduced significantly in elevated extract concentration (250 and 350 ppm) (Fig. 3, 4).

The data of haemolymph glucose in shrimps before and after treatments showed no significant difference. The average level of haemolymph glucose was 25 mg dL^{-1} in the initial of experiment and increased slightly at the end of extract exposure treatment at 33 mg dL^{-1} . Juveniles shrimp immersion in the *Sargassum* extract at lower concentration did not increased the glucose levels, but pathogenic infection of *Vibrio* sp. caused significant shrimp stress which was characterized by a very dramatic rose in glucose level (107 mg dL^{-1}) (Fig. 5).

Survival: Higher percentage of survived shrimp juveniles was found in those that were immersed in lower seaweed concentration compared to higher one. Survival of shrimps immersed in *Sargassum* extract showed that at 150 and 250 ppm treatments was 100% whereas, at 350 ppm, it was only 50% at 72 h post-challenge (Fig. 6).

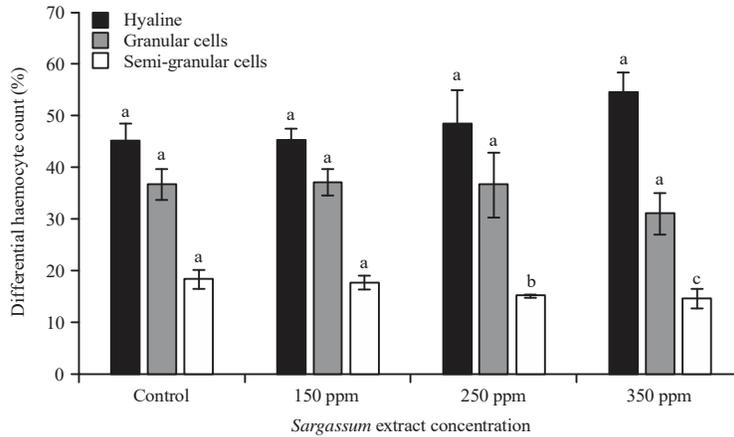

Fig. 3: DHC of immersed vannamei shrimp in the different diluted extract dosages
Different superscript letters indicated significant difference among treatments ($p < 0.05$)

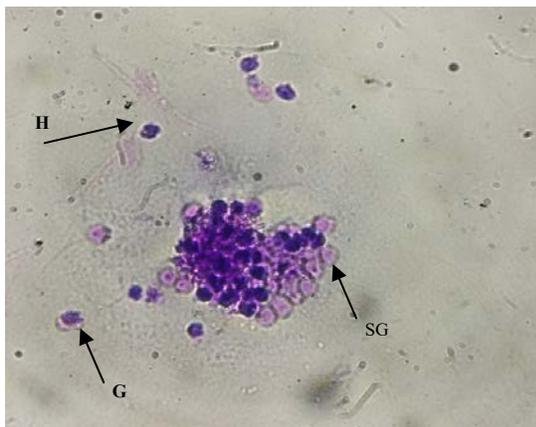

Fig. 4: Morphology of shrimp hemocyte cells
H: Hyaline, G: Granular, SG: Semi-granular

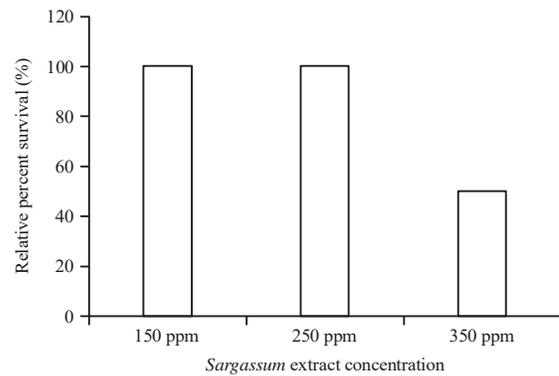

Fig. 6: Relative percent survival (RPS) (%) of juvenile white leg shrimps after immersion and challenged with *Vibrio* sp., at different concentration of seaweed extract

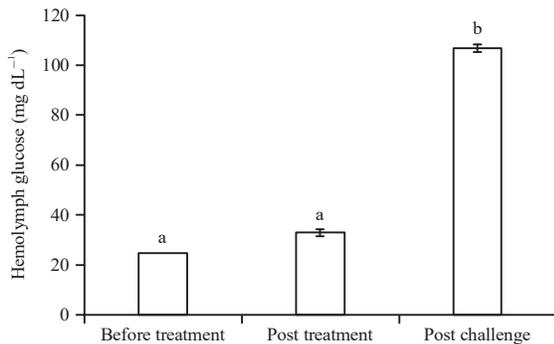

Fig. 5: Level of hemolymph glucose of shrimps exposed by immersion in *Sargassum* extracts 150 ppm (treatment A) and challenged with *Vibrio* bacteria

Histopathology: White leg shrimp juveniles that were challenged with *Vibrio* sp. infection without seaweed extract

immersion treatment showed some clinical signs such as necrosis of the tail and empty intestine (Fig. 7).

Histopathology analysis confirmed the clinical signs observation of shrimp juveniles without seaweed extract treatment. Hepatopancreas histopathology showed that those shrimp exhibited severe damage in their tissues include hyperplasia of cells (H), necrotic cells in nucleus (N) and excessive lipid cell infiltration/lipid degeneration (DL) (Fig. 8). Conversely, hepatopancreas of juvenile shrimps immersed in 150 ppm of seaweed extract showed no change or normal-appearing tissues (Fig. 9) whereas, those 250 ppm showed tissues with minimal damage as indicated by minimal amount of lipid degeneration (DL) and hyperplasia (H) without accompanied by necrotic cells found in tissues (Fig. 10). However, shrimp juveniles immersed in 350 ppm of seaweed extract showed a more moderate damage of tissues as shown by hyperplasia (H) and necrotic (N) with moderate intensity in cells (Fig. 11).

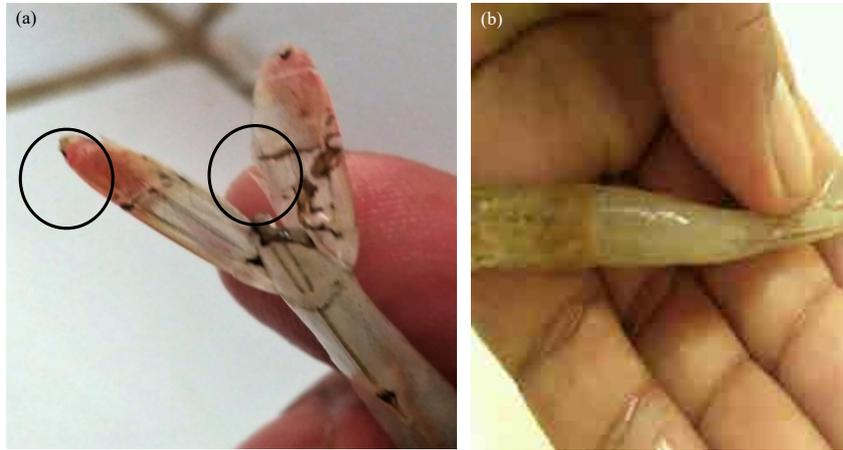

Fig. 7(a-b): Clinical signs of shrimp in control group after 72 h shrimps were challenged with *Vibrio* bacteria. Infected shrimp showing necrosis of the (a) Tail and (b) Pale and empty intestine

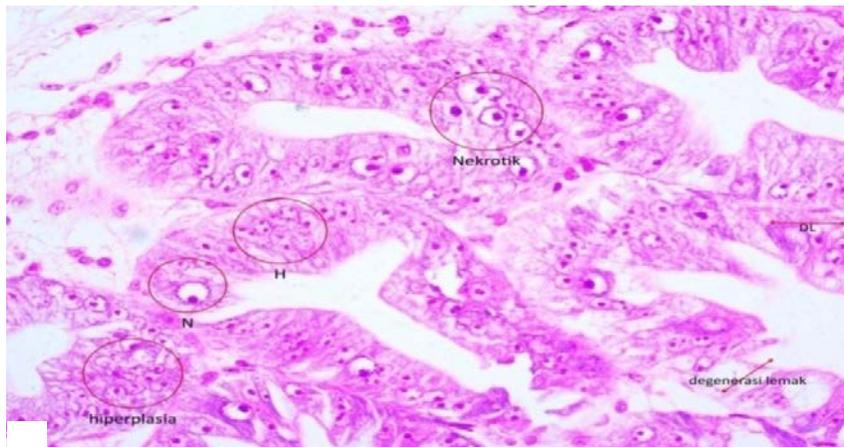

Fig. 8: Histopathology of hepatopancreas in control group (shrimp juveniles without *Sargassum* sp. extract)
H: Hyperplasia, N: Necrotic, DL: Lipid degeneration

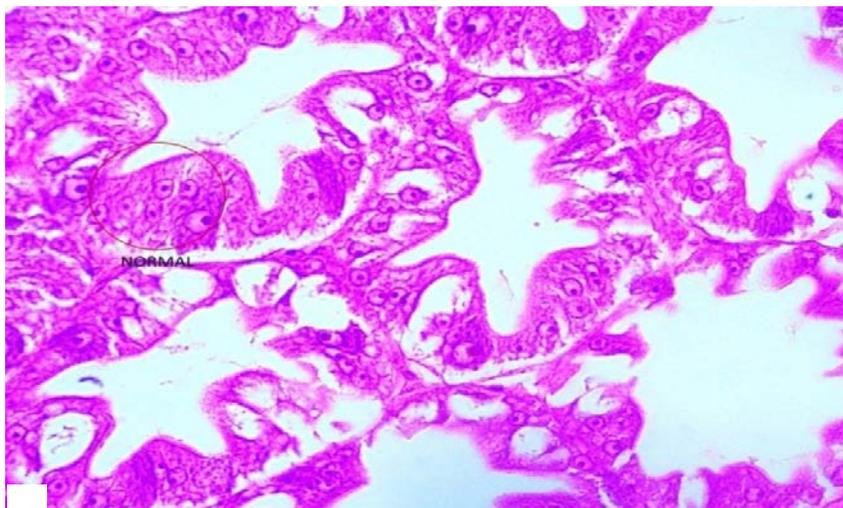

Fig. 9: Hepatopancreas tissues in shrimp immersed with *Sargassum* sp. extract at 150 ppm

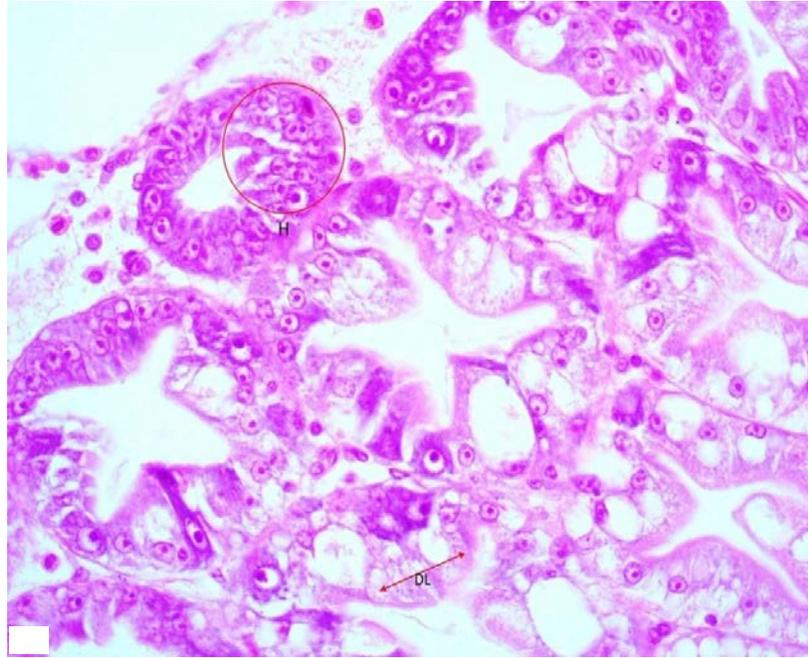

Fig. 10: Histopathology of hepatopancreas in treatment B (shrimp with *Sargassum* sp. extract dose of 250 ppm)
H: Hyperplasia, DL: Lipid degeneration

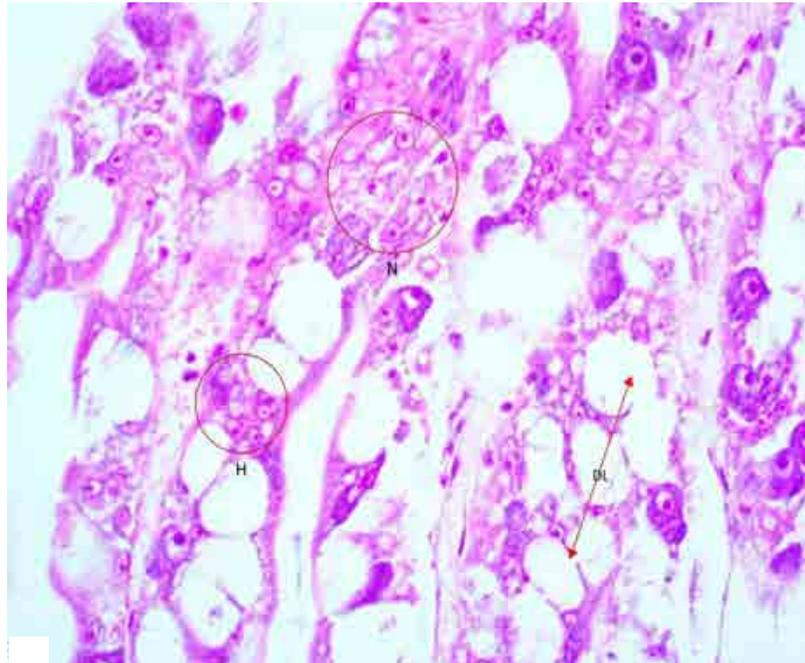

Fig. 11: Histopathology of hepatopancreas in shrimp with *Sargassum* sp. extract at 350 ppm
H: Hyperplasia, N: Necrotic, DL: Lipid degeneration

DISCUSSION

This study showed that lower concentration of seaweed extract may have a better effect on juvenile shrimps blood

parameters after immersion in considerably short time compared to higher concentration or without seaweed extract. The higher number of THC of shrimp immersed in 150 ppm seaweed extract indicated that an appropriate

concentration, *Sargassum* sp. bioactive compounds are capable of enhancing immune response due to the higher chance of creation of phagocytic cells, which is very important in controlling microorganism attacks³². Van de Braak³³, Felix *et al.*²¹, Wang and Chen³⁴ and Maftuch *et al.*³⁵ stated that the increasing number of THC indicated a rise in both cellular and humoral immune response. In the current research, shrimp receiving the *Sargassum* extract through immersion showed an enhanced number of haemocytes that indicates haemocyte proliferation. This implied that immune system of white leg shrimps juvenile was ready to deal with pathogenic infections. However, THC significantly decreased at high concentration of *Sargassum* extract (350 ppm), suggesting that high concentration could paradoxically suppress immune responses (Fig. 2), thus resulting in being easily defeated by pathogens that ultimately leads to low survival (Fig. 6).

Stress is an animal disorder due to sources of inconvenient conditions. There is an increase in glucose hemolymph at the moment of stress to overcome the elevated demands for energy. In the view of Cuzon *et al.*³⁶, if level of glucose in shrimp exceeds 150 mg dL⁻¹, this indicates that the shrimp is stressed and requires higher energy. Herbal compounds have the capacity to inhibit oxygen anion generation and scavenge free radicals. It has been shown that the herbal antioxidant impact is comparable to that of superoxide dismutase, metal-ion chelators and xanthine oxidase inhibitors. *Picrorhiza kurroa* herb used as an antistress compound for shrimps is the finest example³⁷. Stress increases susceptibility to diseases, possibly due to chronic elevated cortisol levels, resulting in immunosuppressive. Stress in crayfish can be indicated from the level of glucose in hemolymph²⁹. This study obviously demonstrated a rise in glucose level up to 107 mg dL⁻¹ due to infection with vibriosis, but stress has not escalated mortality as it was supported by the active compound of *Sargassum* for anti-stress (Fig. 5).

The hepatopancreas histological analysis showed the structural abnormalities in hepatopancreas infected with bacteria. Abnormalities could be seen in the control that was shrimp without immersion extraction treatment *Sargassum* sp. Hepatopancreas is the most important organ for a shrimp organism. Hepatopancreas is a target organ for pathogen infection and environmental changes. Histopathological changes in hepatopancreas may be used as indicators for the assessment of the health of crustaceans especially stress levels and shrimp susceptibility³⁸. Necrosis, haemorrhage and vacuolization of hepatopancreas tubule epithelial reduced cells were among the major disease-related histopathological changes observed in infected shrimps. Necrotic cells and tissues would experience decreased activity and eventually die. Munford *et al.*³¹ stated that necrotic tissue

in an organism can be caused by several factors including bacteria that invade, injury to body parts, trauma, stress and the toxins in the waters. Necrotic is a morphological change which can lead to tissue cell death and shrinking of the nucleus size.

Symptoms of shrimp affected by vibriosis can be identified visually by observing directly both the physical and behavior of shrimps because a sick shrimp will show symptoms that are different from healthy shrimp. The results of the observation of *V. alginolyticus* bacteria on vannamei shrimp showed clinical symptoms and behavior of shrimp. The first day there was a decrease in shrimp appetite, marked shrimp intestinal contents were not full or intermittent and a lot of leftover feed on the basis of maintenance, but not accompanied by clinical symptoms that were significant from pathogenic infections. On day 2, the infection symptoms were seen in Fig. 7, the larvae looked weak and inactive, the head always faced up and the movements were uncontrolled, the shrimp tail was necrotizing, melanosis on the skin, the body of the shrimp looked pale, swimming legs, telson and uropod were reddish. Clinical symptoms detected in test shrimp indicated the presence of the *Vibrio* genus bacterial infection. Similar clinical symptoms have also been reported in shrimps with vibriosis³⁹.

Biologically active substances in seaweed *Sargassum* sp. extracts in this study are tannin, saponin, β -carotene, flavonoids, alkaloids, phenolic, steroid and glycoside¹⁶. Naturally, the main functions of plant secondary metabolites are to protect plants from attack by insects, herbivores and pathogens, or to survive from other biotic and abiotic stresses. Flavonoids are one of the compounds that play an important part in boosting the immune system. Flavonoids are plant secondary metabolites which have shown protective effects on cancer, heart diseases and retinal inflammation in human^{40,41}. Other important metabolite in seaweed extract is β -carotene that is regarded as damaged cells protector by converting the β -carotene into vitamin A which in turn repairs the cells⁴². Alkaloids compounds in seaweed may damage the bacteria nucleic acids (DNA and RNA) as the basic structure of these alkaloids are alkylating agents and other substances that react covalently with purine and pyrimidine bases⁴³. Saponins work in shrimp as antimicrobials, tannins function to inhibit bacteria by denaturing proteins and damaging membranes of bacterial cells by dissolving lipid contained in cell walls. Phenolic acts as a reduction agent, a supplier of hydrogen and a potential agent of chelation. These natural bioactive compounds were assumed have various pharmacologic activities of shrimps^{32,44}. Through a simple method, immersion with the right dose of immunostimulants could be improve the phagocytic capacity response.

The ability of *Sargassum* sp. used in this study to increase the immune system and prevent the emergence of juvenile shrimp disease might also be attributed to several important polysaccharides in the extract. The major polysaccharides that commonly found in seaweed are agar, carrageenan and alginates⁴⁵. When lipopolysaccharides, peptidoglycans and β -1,3-glucan molecules are present commonly found in bacteria and fungi⁴⁶, cellular reaction, responsible for phagocytosis, melanisation, encapsulation and coagulation, is triggered. This has been proven in Arizo *et al.*⁴⁷ study who found that properties of β -glucan present in seaweed *Gracillaria edulis* reacted with binding β -glucan proteins (β GBP) leading to haemocyte degranulation. Furthermore, the phytochemical pathway of brown seaweed *Sargassum* sp. in this study might provide additional protection for shrimps juvenile as shown by DHC number and cytoplasmic granules cells when administered at lower concentration (Fig. 3, 4).

The findings of this study showed that shrimp survival, hemolymph parameters and the histology of hepatopancreas were better when treated with 150 and 250 ppm *Sargassum* sp. This suggests that the sufficient amount of extract of *Sargassum* sp. to enhance immunity thus survival is between 150 and 250 ppm. More studies are needed regarding the inexpensive extraction methods for commercial applications of *Sargassum* extract, extract administration of either oral or immersion methods, its concentrations and the exposure time of shrimp to these extracts (*in vivo*).

CONCLUSION

In conclusion, white shrimp that immersed in the seawater containing the *Sargassum* extract 150 ppm showed significantly increased immune response by increasing the haemocyte count, proportional differential haemocyte, stabilizing hemolymph glucose level and high resistance against *V. alginolyticus* infection.

SIGNIFICANCE STATEMENT

This study discovered the beneficial effects of ethanolic extract of brown marine algae *Sargassum* sp. for the prevention of vibriosis in the culture of juvenile white shrimp. This study will help the researchers to uncover the potential of marine algae to be used as natural antibiotic and immune stimulant in shrimp culture that many researchers were not able to explore. Thus a new concentration on delivering the marine algae extract may be arrived at.

ACKNOWLEDGMENTS

This research was supported by Postgraduate Research Grant 2019 from the Ministry of Research, Technology and Higher Education of the Republic of Indonesia, Contract No. 519e/UN29.20/PPM/2019.

REFERENCES

1. Ackefors, H., 2009. The evolution of a worldwide shrimp industry. *World Aquaculture*, September 2009, pp: 46-55.
2. Iba, W., M.A. Rice and G.H. Wikfors, 2014. Microalgae in Eastern pacific white shrimp, *Litopenaeus vannamei* (Boone 1931) hatcheries: A review on roles and culture environments. *Asian Fish. Sci.*, 27: 212-233.
3. Anderson, J.L., D. Valderrama and D. Jorry, 2016. Shrimp production review. Proceedings of the Global Aquaculture Conference, September 19-22, 2016, Guangzhou China.
4. FAO., 2018. The State of World Fisheries and Aquaculture. Food and Agriculture Organization, Rome, Italy.
5. Novriadi, R., 2016. Vibriosis in aquaculture. *Omni-Akuatika*, 12: 1-12.
6. Saulnier, D., P. Haffner, C. Goarant, P. Levy and D. Ansquer, 2000. Experimental infection models for shrimp vibriosis studies: A review. *Aquaculture*, 191: 133-144.
7. Liu, L., M. Ge, X. Zheng, Z. Tao, S. Zhou and G. Wang, 2016. Investigation of *Vibrio alginolyticus*, *V. Harveyi* and *V. Parahaemolyticus* in large yellow croaker, *Pseudosciaena crocea* (Richardson) reared in Xiangshan Bay, China. *Aquacult. Rep.*, 3: 220-224.
8. Widowati, I., M. Zainuri, H.P. Kusumaningrum, Y. Maesaroh and Y. Hardivillier *et al.*, 2018. Identification of agents causing vibriosis in *Litopenaeus vannamei* shrimp culture in Kendal, Central Java, Indonesia and application of microalgae *Dunaliella salina* and *Tetraselmis chui* as bio-control agents against vibriosis. *Aquacult. Aquar. Conserv. Legisl.*, 11: 101-107.
9. Austin, B. and D. Austin, 2007. *Bacterial Fish Pathogens: Disease of Farmed and Wild Fish*. 4th Rev. Edn., Springer-Praxis Publishing, Chichester, UK, Pages: 552.
10. Grenni, P., V. Ancona and A.B. Caracciolo, 2018. Ecological effects of antibiotics on natural ecosystems: A review. *Microchem. J.*, 136: 25-39.
11. Bulfon, C., D. Volpatti and M. Galeotti, 2015. Current research on the use of plant derived products in farmed fish. *Aquacult. Res.*, 46: 513-551.
12. Reverter, M., N. Tapissier Bontemps, P. Sasal and D. Saulnier, 2017. Use of Medicinal Plants in Aquaculture. In: *Diagnosis and Control of Diseases of Fish and Shellfish*, Austin, B. and A. Newaj-Fyzul (Eds.), Wiley, USA., pp: 223-261.

13. Reverter, M., N. Bontemps, D. Lecchini, B. Banaigs and P. Sasal, 2014. Use of plant extracts in fish aquaculture as an alternative to chemotherapy: Current status and future perspectives. *Aquaculture*, 433: 50-61.
14. Thanigaivel, S., S. Vijayakumar, A. Mukherjee, N. Chandrasekaran and J. Thomas, 2014. Antioxidant and antibacterial activity of *Chaetomorpha antennina* against shrimp pathogen *Vibrio parahaemolyticus*. *Aquaculture*, 433: 467-475.
15. Dhargalkar, V.K. and N. Pereira, 2005. Seaweed: Promising plant of the millennium. *Sci. Cult.*, 71: 60-66.
16. Mulyadi, I. Nur and W. Iba, 2019. Phytochemical test of seaweed extract *Sargassum* sp. *J. Fish. Sci. Innov.*, 3: 22-25.
17. Gioacchini, G., P. Smith and O. Carnevali, 2008. Effects of ergosan on the expression of cytokine genes in the liver of juvenile rainbow trout (*Oncorhynchus mykiss*) exposed to enteric red mouth vaccine. *Vet. Immunol. Immunopathol.*, 123: 215-222.
18. Immanuel, G., M. Sivagnanavelmurugan, T. Marudhupandi, S. Radhakrishnan and A. Palavesam, 2012. The effect of fucoidan from brown seaweed *Sargassum wightii* on WSSV resistance and immune activity in shrimp *Penaeus monodon* (Fab). *Fish Shellfish Immunol.*, 32: 551-564.
19. Fujiki, K., D. Shin, M. Nakao and T. Yano, 1997. Effects of κ -carrageenan on the non-specific defense system of carp *Cyprinus carpio*. *Fish. Sci.*, 63: 934-938.
20. Bagni, M., N. Romano, M.G. Finoia, L. Abelli and G. Scapigliati *et al.*, 2005. Short- and long-term effects of a dietary yeast β -glucan (Macrogard) and alginic acid (Ergosan) preparation on immune response in sea bass (*Dicentrarchus labrax*). *Fish Shellfish Immunol.*, 18: 311-325.
21. Felix, S., P. Robins and A. Rajeev, 2004. Immune enhancement assessment of dietary incorporated marine alga *Sargassum wightii* (Phaeophyceae/Punctariales) in tiger shrimp *Penaeus monodon* (Crustacia/Penaeidae) through prophenoloxidase (proPO) systems. *Indian J. Mar. Sci.*, 33: 361-364.
22. Yeh, S.T., C.S. Lee and J.C. Chen, 2006. Administration of hot-water extract of brown seaweed *Sargassum duplicatum* via immersion and injection enhances the immune resistance of white shrimp *Litopenaeus vannamei*. *Fish Shellfish Immunol.*, 20: 332-345.
23. Huynh, T.G., S.T. Yeh, Y.C. Lin, J.F. Shyu, L.L. Chen and J.C. Chen, 2011. White shrimp *Litopenaeus vannamei* immersed in seawater containing *Sargassum hemiphyllum* var. *chinense* powder and its extract showed increased immunity and resistance against *Vibrio alginolyticus* and white spot syndrome virus. *Fish Shellfish Immunol.*, 31: 286-293.
24. Ye, H., C. Zhou, Y. Sun, X. Zhang, J. Liu, Q. Hu and X. Zeng, 2009. Antioxidant activities *in vitro* of ethanol extract from brown seaweed *Sargassum pallidum*. *Eur. Food Res. Technol.*, Vol. 230. 10.1007%2F950217-009-1147-4.
25. Samadan, G.M., Rustadi, Djumanto and Murwantoko, 2018. Production performance of whiteleg shrimp *Litopenaeus vannamei* at different stocking densities reared in sand ponds using plastic mulch. *Aquacult. Aquar. Conservat. Legisl.*, 11: 1213-1221.
26. Blaxhall, P.C. and K.W. Daisley, 1973. Routine haematological methods for use with fish blood. *J. Fish Biol.*, 5: 771-781.
27. Martin, G.G. and L.B. Graves, 1985. Fine structure and classification of shrimp hemocytes. *J. Morphol.*, 185: 339-348.
28. Amend, D.F., 1981. Potency Testing of Fish Vaccines. In: *Fish Biologies: Serodiagnostics and Vaccines (Development in Biological Standardization, Vol. 49)* anderson, D.P. and H. Hennessen (Eds.). Karger, Basel, Switzerland, ISBN-13: 9783805534710, pp: 447-454.
29. Caldari-Torres, C., W. Banta-Long, A. Bruss, E. Choi and H. Fiegel *et al.*, 2018. Hemolymph glucose levels as a measure of crayfish stress: A methodology using a human glucometer. *FASEB J.*, Vol. 32. 10.1096/fasebj.2018.32.1_supplement.lb224.
30. Takashima, F. and T. Hibiya, 1995. *An Atlas of Fish Histology: Normal and Pathological Features*. 2nd Edn., Kondansha Ltd., Tokyo, ISBN-13: 9781560814122, Pages: 195.
31. Munford, S., J. Heidel, C. Smith, J. Morison, B. Mcconnel and V. Blazer, 2007. *Fish Histology and Histopathology*. U.S. Fish and Wildlife Service, National Conservation Training Center, USA., Pages: 357.
32. Rahman, M.A. and M.S. Islam, 2013. Antioxidant, antibacterial and cytotoxic effects of the phytochemicals of whole *Leucas aspera* extract. *Asian Pac. J. Trop. Biomed.*, 3: 273-279.
33. Van de Braak, K., 2002. Haemocytic defence in black tiger shrimp (*Penaeus monodon*). Ph.D. Thesis, Wageningen University, The Netherlands.
34. Wang, S.H. and J.C. Chen, 2005. The protective effect of chitin and chitosan against *Vibrio alginolyticus* in white shrimp *Litopenaeus vannamei*. *Fish Shellfish Immunol.*, 19: 191-204.
35. Maftuch, E. Prasetyo, A. Sudioanto, M. Rozik and R. Nurdiyani *et al.*, 2013. Improvement of innate immune responses and defense activity in tiger shrimp (*Penaeus monodon* Fab.) by intramuscular administration of the outer membrane protein *Vibrio alginolyticus*. *SpringerPlus*, Vol. 2. 10.1186/2193-1801-2-432
36. Cuzon, G., A.L. Lawrence, G. Gaxiola, C. Rosas and J. Guillaume, 2004. Nutrition of *Litopenaeus vannamei* reared in tanks or in ponds. *Aquaculture*, 235: 513-551.
37. Citarasu, T., G. Immanuel and M.P. Marian, 1998. Effect of feeding *Artemia* enriched with stresstol and cod liver oil on growth and stress resistance in the Indian white shrimp *Penaeus indicus* post larvae. *Asian Fish. Sci.*, 12: 65-75.
38. Nur, I. and Yusnaini, 2018. Parasites and histopathology of infected spiny lobster *Panulirus* spp. cultured in outer of Kendari Bay, Indonesia. *AAFL Bioflux*, 11: 108-117.
39. Huang, H.H., X.L. Liu, J.H. Xiang and P. Wang, 2013. Immune response of *Litopenaeus vannamei* after infection with *Vibrio harveyi*. *Aquaculture*, 406: 115-120.

40. Perez-Cano, F.J. and M. Castell, 2016. Flavonoids, inflammation and immune system. *Nutrients*, Vol. 8. 10.3390/nu8100659.
41. Widodo, A. and R. Pratiwi, 2018. Phytochemical screening, total flavonoid, antioxidant activity and toxicity of ethanol extract *Cleome gynandra* L. herb. *J. Islamic Pharm.*, 3: 41-50.
42. Dulciana, S., J.A.B. Tenório, I.V. Bastos, F.D.S. Mendonca, J.E. Neto, T.G. da Silva and C.S. Ramos, 2016. Chemical and biological studies of β -carotene after exposure to *Cannabis sativa* smoke. *Toxicol. Rep.*, 3: 516-522.
43. Andayani, S., M. Fadjar and M.F. Rahman, 2018. Isolation and identification of jellyfish alkaloid (*Bougainvillia* sp) as immunostimulant to profile of protein and fagosome activity of tiger grouper (*Epinephelus fuscoguttatus*). *Aquacult. Indonesiana*, 18: 67-71.
44. Nithya, T.G., J. Jayanthi and M.G. Ragunathan, 2016. Antioxidant activity, total phenol, flavonoid, alkaloid, tannin and saponin contents of leaf extracts of *Salvinia molesta* DS Mitchell (1972). *Asian J. Pharm. Clin. Res.*, 9: 200-203.
45. Pereira, L., 2018. Biological and therapeutic properties of the seaweed polysaccharides. *Int. Biol. Rev.*, Vol. 2.
46. Yepiz-Plascencia, G., T.G. Galvan, F. Vargas-Albores and M. García-Bañuelos, 2000. Synthesis of hemolymph high-density lipoprotein β -glucan binding protein by *Penaeus vannamei* shrimp hepatopancreas. *Mar. Biotechnol.*, 2: 485-492.
47. Arizo, M.A., R.A. Beroncal, W.A. Chua, J.J. Lim, K.C. Rogando and M.B. Maningas, 2016. Immune response of *Macrobrachium rosenbergii* immersed in aqueous extract of *Gracilaria edulis* challenged with white spot syndrome virus. *Aquacult. Aquarium Conserv. Legisl.*, 9: 215-226.