

Double Pylorus

Joye Varghese, Vallath Balakrishnan, Prem Nair and Venkadeswaran Anantha Narayanan
Amrita Institute of Medical Sciences and Research Centre, Kochi, India

CASE HISTORY

A 73 years old man attended the outpatient clinic with vague abdomen pain. As he had recent episode of right sided hemiplegia, he was taking tablet aspirin 150 mg daily for last 4 weeks. There was no history suggestive of hematemesis or melena. On examination, he was conscious and his vital signs were stable. Gastroscopy was done (Fig. 1).

Question:

What is the diagnosis?

Answer: Double pylorus or Gastroduodenal fistula.

DOUBLE PYLORUS

Double communications between gastric antrum and duodenal bulb is known as double pylorus. It is also known as epipyloric gastroduodenal fistula or antroduodenal fistula. It is an uncommon condition; <100 cases have been reported in literatures since the first case report on 1969 by Smith and Tuttle (1969) and Hegedus *et al.* (1978). As there is no specific gastrointestinal symptom due to double pylorus, most often it is diagnosed by gastroscopy while performing for other indications.



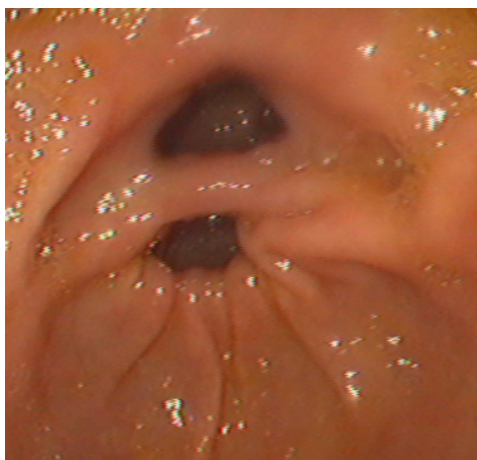

Fig. 1: Gastroduodenal fistula

Literatures reveal that its overall prevalence varies from 0.06-0.4% with male predominance (male:female ratio 2:1).

It is one of the consequences of peptic ulcer disease, particularly gastric ulcer rather than duodenal ulcer (Smith and Tuttle, 1969; Kothandaraman *et al.*, 1983; Cappelletti *et al.*, 1983).

Proposed mechanism for peptic ulcer induced double pylorus is perforation of underlying muscle layer by ulcer followed by fistula formation and re-epithelialisation (Kothandaraman *et al.*, 1983).

Rohde *et al.* (1975) described this phenomenon by serial gastroscopy examinations in ulcer disease patients.

Association of helicobacter pylori has been observed as a case report series (Safatle-Ribeiro *et al.*, 1999; Akazawa *et al.*, 2005).

There are no reports regarding long-term complications of double pylorus. Even though, there is no specific medical therapy to asymptomatic double pylorus, those who has had gastric outlet obstruction by double pylorus, separation of mucosal bridge between the two openings by endoscopically using sphincterotome has successfully relieve gastric outlet obstruction symptoms (Graham *et al.*, 1994).

REFERENCES

- Akazawa, Y., Y. Mizuta, M. Osabe, T. Nakamura and S. Morikawa *et al.*, 2005. A case of double pylorus caused by recurrent gastric ulcer: A long-term endoscopic observation. *Dig. Dis. Sci.*, 50: 2125-2128.
- Cappelletti, F., S. Recchia, L. Bonardi, M. Rizzetto and G. Verme, 1983. Gastroduodenal fistula complicating a prepyloric ulcer. *Gastrointest. Endosc.*, 29: 111-113.
- Graham, S.M., F. Lin and J.L. Flowers, 1994. Symptomatic double channel pylorus- successful treatment with biliary sphincterotome. *Surg. Endosc.*, 8: 792-793.
- Hegedus, V., P.E. Poulsen and J. Reichardt, 1978. The natural history of the double pylorus. *Radiology*, 126: 29-34.

- Kothandaraman, K.R., K.P. Kutty, K.A. Hawken and J.A. Barrowman, 1983. Double pylorus in evolution. *J. Clin. Gastroenterol.*, 5: 335-338.
- Rohde, H., H. Troidl and M. Fischer, 1975. Antral duodenal fistula following penetration and perforation of a prepyloric ulcer into the duodenal bulb. *Gastrointest. Endosc.*, 22: 99-101.
- Safatle-Ribeiro, A.V., U. Ribeiro Jr., A. Habr-Gama and J.J. Gama-Rodrigues, 1999. Double pylorus: Case report and review of the literature. *Rev. Hosp. Clin. Fac. Med. Sao Paulo.*, 54: 131-134.
- Smith, V.M. and K.W. Tuttle, 1969. Gastroduodenal (pyloric) band. *Gastroenterology*, 56: 331-336.