

# Research Journal of **Parasitology**

ISSN 1816-4943



www.academicjournals.com

Research Journal of Parasitology 10 (4): 142-150, 2015 ISSN 1816-4943 / DOI: 10.3923/jp.2015.142.150 © 2015 Academic Journals Inc.



# Detection of *Toxoplasma gondii* (Apicomplexa: Sarcocystidae) in the Brown Dog Tick *Rhipicephalus sanguineus* (Acari: Ixodidae) Fed on Infected Rabbits

<sup>1</sup>Sobhy Abdel-Shafy, <sup>2</sup>Rafaat M. Shaapan, <sup>1</sup>Khaled A. Abdelrahman, <sup>1</sup>Amira H. El-Namaky, <sup>1</sup>Faten A.M. Abo-Aziza and <sup>1</sup>Hala A. Abou Zeina <sup>1</sup>Department of Parasitology and Animal Diseases, Veterinary Research Division, National Research Center, Giza, Egypt <sup>2</sup>Department of Zoonotic Diseases, Veterinary Research Division, National Research Center, Giza, Egypt

Corresponding Author: Rafaat M. Shaapan, Department of Zoonotic Diseases, Veterinary Research Division, National Research Center, P.O. Box 12622, El-Tahrir Street, Dokki, Giza, Egypt Tel: 00202-25272439/002-0105280571 Fax: 00202-33371362

# ABSTRACT

The brown dog tick *Rhipicephalus sanguineus* is a three-host tick that feeds primarily on dog and occasionally on other hosts, including human. Toxoplasmosis is generally considered the most important disease that causing abortion of both pregnant women and different female animals throughout the world. Therefore, the aim of this study was to determine the ability of the brown dog tick R. sanguineus to acquire Toxoplasma infection through feeding its larvae on experimentally infected rabbits with T. gondii. The R. sanguineous larvae were feed on rabbits experimentally infected with locally isolated virulent Toxoplasma gondii strain. Nymphs moulted from these larvae were investigated to detect the presence of T. gondii specific B1 gene DNA using PCR at 193 bp. Histological examination for liver, lung and heart of experimentally infected rabbits was performed to confirm the infection of animals with T. gondii. The histopathological examination of infected rabbit tissues (heart, lung liver) revealed infiltration of T. gondii tachyzoites and polymorph nuclear inflammatory cells in addition the presence of different tissue alterations and degeneration other than that in normally histological tissues of non-infected rabbits. The nymphs of R. sanguineus were free from T. gondii. Further investigations are needed on the other developmental stages of R. sanguineus to ensure the ability of this tick species in transmission of T. gondii.

Key words: Ixodid tick, Toxoplasma gondii, transmission, histology, PCR

# INTRODUCTION

*Rhipicephalus sanguineus*, commonly known as the brown dog tick, is a three-host tick that feeds primarily on dogs. As other ixodid ticks, *R. sanguineus* undergo four developmental stages: Egg, larva, nymph and adult. Immature stages can be found on rodents and other small mammals. Adults usually parasitize larger animals, including humans. Adult females of *R. sanguineus* feed on the host for 5-21 days, drop off and lay eggs in sheltered places. After incubation, small larvae hatch from the eggs and immediately begin to look for a host. Larvae feed for 3-10 days, before drop off the host to molt into nymphs. The larva molting period ranges from 5-15 days. Nymphs resemble adults in form and feed for 3-11 days before drop off the host to develop into adults.

Unfed *R. sanguineus* larvae can survive for approximately eight months, whereas, unfed nymphs and adults can survive for 6 and 19 months. *R. sanguineus* ticks are widely distributed around the world and they are known vectors of pathogens, such as *Babesia canis*, *Ehrlichia canis* and *Rickettsia conorii* (Dantas-Torres, 2008).

Toxoplasma gondii is a single-celled parasite of all warm-blooded hosts that is distributed worldwide. The organism can infect a wide range of animal species and man as an intermediate hosts. Cats are the definitive hosts which are the main reservoirs of the infection because they are the only hosts that can excrete the resistant stage (oocysts) of the parasite in the feces. Humans become infected by eating undercooked meat from infected animals or ingestion of food and water contaminated with oocysts. The infection causes mental retardation and loss of vision in children and abortion in pregnant women and livestock (Sreekumar *et al.*, 2005; Shaapan, 2015). Once the *T. gondii* tachyzoites infective stages were invade host they multiply by endodyogony in host tissue and might form pseudo cysts filled with crescent or banana shaped centrally located nucleus and when cysts disintegrated it spread by host blood lead to parasitemia and invade other cells. The tachyzoites might be engulfing by phagocytic cells widely distributed throughout the body (Shaapan *et al.*, 2008; Dubey, 2010).

A little known literature studied the presence of *Toxoplasma gondii* in a few species of tick such as *Ornithodoros* spp., *Ixodes* spp. and *Amblyomma* spp. and their ability to transmit *T. gondii*. Jagow and Hoffmann (1970) found that *Toxoplasma* lived in nymph and adult of *Ornithodoros moubata* up till 10 and 2 days, respectively. They added that transmission was unsuccessful either through sucking, or with the next stage of the same ticks or through the F1-generation of the ticks infected with *Toxoplasma*. Moreover, Castellani (1970) studied the transmission of *Toxoplasma gondii* by ticks of the *Ornithodorus* genus. However, Gidel and Provost (1965) isolated *Toxoplasma gondii* from naturally infected *Ixodidae* of the genus *Amblyomma*. In Egypt, a unique study conducted by Rifaat *et al.* (1963), who studied natural *Toxoplasma* infection sought in bloodsucking arthropods at Aburawash, Giza. In experiments on the possibility of natural infection of tick females, nymphs and larvae of *Ixodes ricinus* during sucking on animals having toxoplasmosis, a positive result was obtained only in nymphs (Derylo *et al.*, 1977). They had obtained a positive result only with nymphs when they carried out experiments to determine the possibility of nymphs and females of *I. ricinus* transmitting the invasion by intermittent sucking.

Recently, Polymerase Chain Reaction (PCR) is used in detection of *Toxoplasma* infection in ticks. Sroka *et al.* (2002) detected the presence of *Toxoplasma gondii* DNA PCR test in 2 out of 92 *Ixodes ricinus* ticks (2.8%) collected in the woodlands of eastern Poland. Therefore, they suggested that ticks of this species may be involved in the spread of toxoplasmosis under natural conditions. Sroka *et al.* (2008) examined a batch of 259 *Ixodes ricinus* ticks collected by flagging in woodlands of North-Western Poland (Szczecin area) for the presence of *Toxoplasma gondii* DNA with nested PCR. They revealed that 12.7% of *I. ricinus* ticks were infected with *T. gondii*. They homogenized and inoculated into mice another batch of 340 *I. ricinus* ticks from Szczecin area. Subsequently, the biological material obtained from inoculated mice was also examined with nested PCR for the presence of *Toxoplasma gondii* DNA. Samples from brains and other organs of 60 inoculated mice showed 44 positive results for *T. gondii* DNA. Sroka *et al.* (2009) examined a total of 715 *Ixodes ricinus* ticks from Eastern Poland for the presence of *Toxoplasma gondii*, using PCR and nested-PCR methods. They recorded 12.6% tick infection with *T. gondii*.

Although, the public health importance of *T. gondii* in worldwide and there is a lack of data on its spreading through ticks. Therefore, the aim of this study was to determine the ability of the brown dog tick *R. sanguineus* to acquire *Toxoplasma* infection through feeding its larvae on rabbits experimentally infected with *Toxoplasma gondii*.

# MATERIALS AND METHODS

**Toxoplasma gondii strain:** Local virulent *T. gondii* strain was isolated from tissues of Egyptian slaughtered sheep and maintained by intra peritoneal propagation in mice according to the procedures described by Shaapan and Ghazy (2007). The *T. gondii* strain was used for experimental infection of rabbits and as control strain in PCR detection.

**Rhipicephalus sanguineus tick:** The brown dog tick *Rhipicephalus sanguineus* were collected from dogs in Abo Rawash village, Giza governorate during the summer season 2014. Male and female adult ticks were identified according the keys of Hoogstraal (1956) and Estrada-Pena *et al.* (2004). The fully engorged females were chosen and incubated at 27±2°C and 75% relative humidity in order to lay eggs that maintained in the same incubation conditions until they hatched to larvae. One week post hatching, larvae were used in the experiment.

**Experimental design:** Nine healthy New-Zeeland white rabbits were used in the experimental infection with *T. gondii*. The range of weight was 2.0-2.5 kg per rabbit. The rabbits were divided into three groups, 3 rabbits of each and kept under insect free condition.

**First group:** This group was experimentally infected by subcutaneous inoculation with the tachyzoites of the *T. gondii* strain using method of Sharma and Dubey (1981) the tachyzoites were freshly obtained from pooled peritoneal exudates recovered from previously inoculated mice 2-3 days earlier and counted using haemocytometer to determine their count per mL. The dose of infection for each rabbit was  $2 \times 10^6$  tachyzoites. This first group of rabbit was infested by *R. sanguineus* larvae according the methodology of Abdel-Shafy *et al.* (2008) at the day rabbits injected with *T. gondii*. Larvae were placed inside a feed capsule consisting of a plastic tube (2.5 cm of diameter and 3 cm of height) glued on the shaved backs of rabbits (2 capsules for each). Wooden collar used on rabbits to prevent grooming (Szabo and Bechara, 1997). A total of 200 larvae (100 for each capsule) were fed on each rabbit. Larvae were initially checked at 72 day post infestation to observe their feeding and dropping.

**Second group:** This group was experimentally infected by *T. gondii* strain by the way described in the first group and maintained without tick infestation, so considered as positive control group.

**Third group:** This group was considered as negative control group which maintained without T. gondii infection and R. sanguineus infestation. Four days post injection with T. gondii or tick infestation, larvae dropped and incubated at the same conditions mentioned above until they moulted to nymphs. One week post moulting, nymphs were preserved in ethanol for molecular investigation.

# Molecular examination

**Extraction and isolation of DNA:** Extraction and isolation of DNA from *R. sanguineus* nymph in which DNA was purified by using a QIAamp blood kit (Qiagen Inc.) according to the manufacturer's protocol. Briefly, the tissues were lysed and digested with 1.8 mg of Qiagen's protease per ml for 2 h at 70°C, after which the samples were applied to DNA purification spin columns. The columns were washed twice and the DNA was eluted from the columns with 50  $\mu$ L TE buffer. While, the extraction and isolation of DNA from ticks was the same procedure except increasing the lysis duration to be overnight lysis. A 5  $\mu$ L aliquot of the DNA sample was used as the template in PCR.

**Detection of** *Toxoplasma gondii* by PCR: *Toxoplasma gondii* DNA was initially confirmed by PCR amplification of the repetitive and conserved gene B1 (Burg *et al.*, 1989; Ponce and Gomez, 2003). Positive control was DNA from RH strain and negative control was distilled water in presence of primers. Two oligonucleotides were synthesized on (MWV) DNA synthesizer. Oligonucleotide primers used to initiate DNA amplification were complementary to segments of the Bi gene of *T. gondii* (5'-GGAACTGCATCCGTTCATGAG-3' and 5'-TCQTfAAAGCGTTCGTGGTC-3'). The amplification reactions were performed with the thermostable DNA polymerase (Taq; Fermentus). Briefly, 2.5 U of Taq polymerase was used in a 100 µL reaction volume with 10 mM Tris (pH 8.3) -2.5 mM MgCl2-100 mM deoxynucleoside triphosphates (Pharmacia)-each oligo at 1.0 mM. Samples were amplified for 35 cycles in an automated PCR machine. Each cycle consisted of 1 min of denaturation at 94°C, 1 min at the annealing temperature of 55°C and 50 sec of extension at 72°C. The final extension step continued for an additional 5 min.

**Histological examination:** All control and infected rabbits were slaughtered at 7-10 days post infection then dissected to remove the internal organs such as liver, lung and heart. Histopathological examination was conducted according to the methodology of Drury and Wallington (1980) and Bancroft *et al.* (1996). Tissue specimens were taken from liver, lung, kidney and heart of each rabbit in all groups immediately after sacrifice at the end of the experiment. These tissues were then fixed in 10% formol-saline. The specimens were dehydrated, cleared and embedded in paraffin blocks. Paraffin sections of 5  $\mu$ m thickness were prepared, stained with hematoxylin and eosin and examined microscopically.

# RESULTS

**Detection of** *Toxoplasma gondii* in *Rhipicephalus sanguineus* nymphs: *Toxoplasma* specific B1 gene PCR amplicon was not detected on 2% agarose gel stained with ethidium bromide from *R. sanguineous* larvae and from rabbit organs-infected by *T. gondii*.

**Detection of** *Toxoplasma gondii* in rabbit organs: Histopathological studies of heart, lung and liver of non-infected and *T. gondii* experimentally infected rabbits through microscopical examination of paraffin embedded sections stained with hematoxylin and eosin revealed that normal histological picture heart, lung and liver tissue specimens from non-infected rabbits shown in Fig. 1a, 2a and 3a, respectively. On the other hand, infected rabbit heart revealed presence of myocytes and multi-focal interstitial myocarditis with infiltration of lymphocytes, macrophages and few neutrophils with free tachyzoites were seen in cardiac myocytes bordering the lesions and among inflammatory cells (Fig. 1b). Infiltration of large numbers of mononuclear cells among

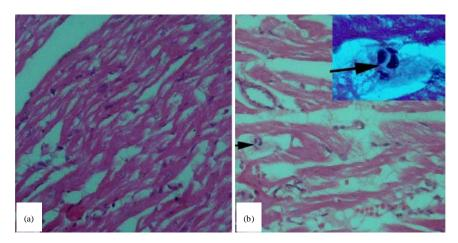

Fig. 1(a-b): (a) No-infected and (b) Infected *Toxoplasma gondii* heart tissues with infiltrated *Toxoplasma gondii* tachyzoites (black arrow)

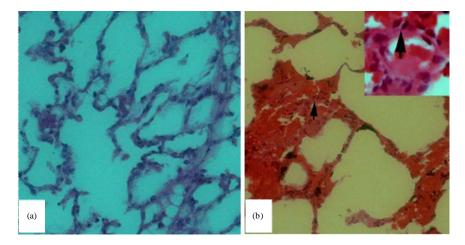

Fig. 2(a-b): (a) No-infected and (b) Infected *Toxoplasma gondii* lung tissues with infiltrated *Toxoplasma gondii* tachyzoites (black arrow)

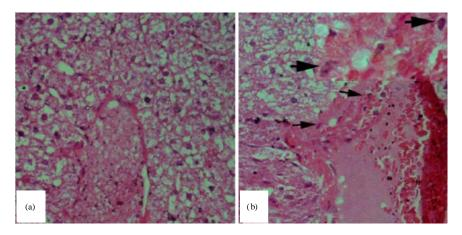

Fig. 3(a-b): (a) No-infected and (b) Infected *Toxoplasma gondii* liver tissues with infiltrated *Toxoplasma gondii* tachyzoites (black arrow)

myocytes and foci of extravasated erythrocytes between the bronchioles were easily recognized, in addition few scattered *T. gondii* tachyzoites in infected rabbit lung tissue (Fig. 2b). Scattered infiltration of eosinophils singly or in small clusters and focal areas of mild degenerative changes in the form of hydropic degeneration and large number of *T. gondii* were also seen in infected rabbit liver tissue (Fig. 3b).

### DISCUSSION

Toxoplasma gondii is an obligatory intracellular parasitic protozoan transmitted by ingestion of uncooked infected meat with tachyzoite and contaminated water or food with oocysts (Dubey, 2008). Oral transmission by consumption of raw meat is regarded as the only route of primary infection. However, this route hardly explains the common occurrence of T. gondii in a variety of hosts, such as domestic mammals and birds, which are unlikely to contract primary infection orally through meat consumption. Thus, some other transmission routes of transmission T. gondii have been considered by skin lesions and transmission by arthropods (Woke et al., 1953). Previous studies have raised the possibility of transmission by blood-sucking arthropods, in particular, ticks (Woke et al., 1953; Derylo et al., 1977; Sroka et al., 2002, 2009). Sroka et al. (2009) isolated *Toxoplasma* strains from naturally infected *Ixodes recinus* ticks suggesting that this tick species may have a role in the spread of toxoplasmosis under natural conditions. Although transmission of T. gondii by ticks is not major route for human infection, cases of human toxoplasmosis associated with tick bites have been described (Singh et al., 1965). Therefore, this study was conducted to determine the ability of R. sanguineus to acquire Toxoplasma infection through feeding its larvae on rabbits experimentally infected with T. gondii. Then, the experimentally infected larvae were allowed to moult into nymphs that were investigated by using PCR for the presence of *Toxoplasma* DNA. Additionally, histological examinations were performed on liver, lung and heart of infected rabbits to confirm the *Toxoplasma* infection.

The results of the present study clarified that the infection of rabbits with *T. gondii* succeeded due to the tachyzoites were observed in the cross sections of all tested organs (liver, lung and heart). Lesions found by the histopathological examination of the different tissues (heart, lung and liver) of the experimentally infected rabbits in our study found were consistent to the ones demonstrated by other authors who studied lesions in animals and man (Morales *et al.*, 1996; Esteban-Redondo *et al.*, 1999). Tissues harboring *T. gondii* tachyzoites in this study most frequently were the heart and liver tissue, but organisms were detected less frequently in the lung this in agreement with results obtained by Prickett *et al.* (1985), Da Silva and Langoni (2001) and Shaapan and Ghazy (2007).

The brown dog tick *R. sanguineus* is three-host tick and it has a chance to spread a pathogen through a wide range of hosts in a lower time comparing with other ixodid tick species infested domestic animals in Egypt. The main concept of this study was to evaluate the ability of *R. sanguineus* larvae to acquire *Toxoplasma* infection and preserved the tachyzoite alive inside their body until they moult to nymphs. To achieve this goal, infestation by larvae and infection with *Toxoplasma* were done together at the same time because the feeding period of larvae is not more than four days. The nymph and adult stages of *R. sanguineus* will be evaluated for acquiring infection with *Toxoplasma* in forthcoming research. Results of the present research revealed that nymph moulted from larvae fed on infected rabbits with *Toxoplasma* were negative when the

nymph specimens were investigated by PCR. In spite of this negative finding this study is considered the first research work that evaluated the larvae of one ixodid tick species namely *R. sanguineus* for acquiring *Toxoplasma* infection. The negative result may attribute to the inoculation dose of *T. gondii* was low that led to the parasitemia in blood was very low. This negative finding may indicate to *R. sanguineus* larvae has not ability to acquire *T. gondii* infection. To confirm this finding, more doses of *Toxoplasma* should be evaluated.

The negative *Toxoplasma* in nymphs moulted from larvae that fed on infected rabbits with *Toxoplasma* means that the larvae have not ability to acquire *Toxoplasma* infection. This result agrees with that recorded before by Derylo *et al.* (1977), who found that the nymphs of *Ixodes ricinus* are most susceptible to infection with *T. gondii* and they reported that the role of ticks in transmitting of toxoplasmosis should be considered in further investigations. They also added that *Toxoplasma* artificially (intracoelomatically) introduced into the organism of *I. ricinus* females can penetrate and multiply in hypoderma, salivary glands, peritracheal connective tissue and muscular tissue. Moreover, Jagow and Hoffmann (1970) found that *Toxoplasma* lived in Nymphs and adults of *Ornithodoros moubata* up till 10 and 2 days, respectively. They also found transmission was unsuccessful either through sucking or with the next stage of the same ticks or through the F1-generation of the ticks infected with *Toxoplasma*. Whereas, Gidel and Provost (1965) isolated *Toxoplasma gondii* from to the genus *Amblyomma* parasiting a bovine in Centre African Republic by inoculation into rabbits and guinea pigs and proved pathogenic for mice.

The PCR techniques are most helpful tool to understand the role of ticks in transmitting Toxoplasma. Recently, a few researches were conducted using PCR on the ticks as vectors of toxoplasmosis (Sroka et al., 2002, 2009; Asman et al., 2015). All of them screened the natural infection of Ticks with Toxoplasma. Sroka et al. (2002) detected T. gondii DNA was by PCR in 2 out of 92 I. ricinus ticks (2.8%) collected in the woodlands of eastern Poland. They suggested that ticks of this species may be involved in the spread of toxoplasmosis under natural conditions. The total examined ticks (92) included nymphs, male and females which were unfed and collected by flagging technique. The two positive I. ricinus ticks were unfed females. This means that the two females were infected by the individual of the previous stage (nymph) that fed on infected host with Toxoplasma under natural conditions. Sroka et al. (2009) examined unfed 715 I. ricinus ticks collected by flagging method for the presence T. gondii, using PCR and nested-PCR methods. The overall percentage of tick infection with T. gondii was 12.6%. The highest proportions of infections (23.5%) were detected in females, among all the developmental stages (4.4% in nymphs and 13.2% in males). This means that the nymphs are most acquiring Toxoplasma infection as reported before by Derylo et al. (1977). Incomparable with the present study the nymphs revealed positive infection. This means that the larvae of *I. ricinus* have ability to acquire *Toxoplasma* infection and the infection pass to the next stage. Asman et al. (2015) collected I. ricinus ticks from vegetation and pets in the spring period of their activity on the territory of the Tarnogórski district, Poland and examined them for the presence of T. gondii using nested PCR. They found that the percent of T. gondii infection in ticks collected from vegetation were 76.10, 75 and 5.55% in females, males and nymphs, respectively in Tarnogórski area. The T. gondii infection in ticks collected from pets was 96.42 and 100% in ticks fed on dogs and cats, respectively. The vegetation results give an indication to the larvae have low ability to acquire T. gondii infection, while nymphs are more susceptible to infection with T. gondii.

### CONCLUSION

All tested organs of infected rabbits (liver, lung and heart) revealed the presence of tachyzoites of *T. gondii*. The nymphs moulted from infected larvae of *R. sanguineus* were free from *T. gondii*. Further investigations are needed on the other developmental stages of *R. sanguineus* to ensure the ability of this tick species in transmission of *T. gondii*.

### REFERENCES

- Abdel-Shafy, S., M.S. Mahmoud and M.M. Abdel-Aziz, 2008. Evaluation of crude and fractionated gut extract antigens for protection against camel tick *Hyalomma dromedarii* (Acari: Ixodidae). J. Entomol., 5: 91-102.
- Asman, M., K. Solarz, P. Cuber, T. Gasior and P. Szilman *et al.*, 2015. Detection of protozoans Babesia microti and Toxoplasma gondii and their co-existence in ticks (Acari: Ixodida) collected in Tarnogorski district (Upper Silesia, Poland). Ann. Agric. Environ. Med., 22: 80-83.
- Bancroft, J.D., A. Stevens and D.R. Turner, 1996. Theory and Practice of Histological Techniques. 4th Edn., Churchill, Livingston, New York, London, San Francisco, Tokyo.
- Burg, J.L., C.M. Grover, P. Pouletty and J.C. Boothroyd, 1989. Direct and sensitive detection of a pathogenic protozoan, *Toxoplasma gondii*, by polymerase chain reaction. J. Clin. Microbiol., 27: 1787-1792.
- Castellani, P.M., 1970. Transmission of *Toxoplasma gondii* by ticks of the *Ornithodorus genus*. Giornale di Malattie Infettive e Parassitarie, 22: 226-227.
- Da Silva, A.V. and H. Langoni, 2001. The detection of *Toxoplasma gondii* by comparing cytology, histopathology, bioassay in mice and the Polymerase Chain Reaction (PCR). Vet. Parasitol., 97: 193-200.
- Dantas-Torres, F., 2008. The brown dog tick, *Rhipicephalus sanguineus* (Latreille, 1806) (Acari: Ixodidae): From taxonomy to control. Vet. Parasitol., 152: 173-185.
- Derylo, A., S. Tos-Luty, J. Dutkiewicz and J. Uminski, 1977. [Participation of *Ixodes ricinus* L. ticks in the biology and transmission of *Toxoplasma gondii*]. Wiadomosci Parazytologiczne, 24: 585-595.
- Drury, R.A.B. and E.A. Wallington, 1980. Carleton's Histological Technique. 4th Edn., Oxdford University Press, Oxford, New York.
- Dubey, J.P., 2008. The history of *Toxoplasma gondii*-the first 100 years. J. Eukaryotic Microbiol., 55: 467-475.
- Dubey, J.P., 2010. Toxoplasmosis of Animals and Humans. 2nd Edn., CRC Press Inc., Boca Raton, FL., USA., ISBN-13: 9781420092363, Pages: 336.
- Esteban-Redondo, I., S.W. Maley, K. Thomson, S. Nicoll, S. Wright, D. Buxton and E.A. Innes, 1999. Detection of *T. gondii* in tissues of sheep and cattle following oral infection. Vet. Parasitol., 86: 155-171.
- Estrada-Pena, A., A. Bouattour, J.L. Camicas and A.R. Walker, 2004. Ticks of Domestic Animals in the Mediterranean Region: A Guide to Identification of Species. 1st Edn., University of Zaragoza, Edinburgh, ISBN: 9788496214187, Pages: 131.
- Gidel, R. and A. Provost, 1965. Isolation of *Toxoplasma gondii* in naturally infected Ixodidae of the genus *Amblyomma*. Annales de Institut Pasteur, 109: 613-616.
- Hoogstraal, H., 1956. African Ixodoidea: Ticks of the Sudan. University of Minnesota, Cairo, Egypt, pp: 1101.

- Jagow, M. and G. Hoffmann, 1970. Experiments on the transmission of *Toxoplasma gondii* in various developing stages of *Ornithodoros moubata*. Zeitschrift fur Parasitenkunde, 33: 246-251.
- Morales, J.A., M.A. Pena and J.P. Dubey, 1996. Disseminated toxoplasmosis in a captive porcupine (*Coendou mexicanus*) from Costa Rica. J. Parasitol., 82: 185-186.
- Ponce, N. and J.E. Gomez, 2003. Estandarizacion y validacioncl*i*nicade la prueba de reaccionencadena de la polimerasa (PCR) paradiagnostico de toxoplasmosis cerebral enpacientes infecta dosporel VIH. Infectio, 7: 8-14.
- Prickett, M.D., D.W. Dreesen, W.D. Waltman, J.L. Blue and J. Brown, 1985. Correlation of tissue infection and serologic findings in pigs fed *Toxoplasma gondii* oocysts. Am. J. Vet. Res., 46: 1130-1132.
- Rifaat, M.A., A.A. Soliman and T.A. Morsy, 1963. Natural *Toxoplasma* infection sought in bloodsucking arthropods at Aburawash, Giza, UAR. J. Trop. Med. Hygiene, 66: 152-155.
- Shaapan, R.M. and A.A. Ghazy, 2007. Isolation of *Toxoplasma gondii* from horse meat in Egypt. Pak. J. Biol. Sci., 10: 174-177.
- Shaapan, R.M., 2015. The common zoonotic protozoal diseases causing abortion. J. Parasitic Dis. 10.1007/s12639-015-0661-5
- Shaapan, R.M., F.A. El-Nawawi and M.A.A. Tawfik, 2008. Sensitivity and specificity of various serological tests for the detection of *Toxoplasma gondii* infection in naturally infected sheep. Vet. Parasitol., 153: 359-362.
- Sharma, S.P. and J.P. Dubey, 1981. Quantitative survival of *Toxoplasma gondii* tachyzoites and bradyzoites in pepsin and in trypsin solutions. Am. J. Vet. Res., 42: 128-130.
- Singh, I., S.M. Basu, D. Narsimhan, D.N. Sardana and C.C. Kapila *et al.*, 1965. Haemorrhagic disease following tick bites suspected toxoplasmosis. Lancet, 285: 834-838.
- Sreekumar, C., D.E. Hill, K.B. Miska, M.C.B. Vianna, L. Yan, R.L. Myers and J.P. Dubey, 2005. Genotyping and detection of multiple infections of *Toxoplasma gondii* using pyrosequencing. Int. J. Parasitol., 35: 991-999.
- Sroka, J., A. Wojcik-Fatla, J. Zwolinski, V. Zajac, M. Sawczuk and J. Dutkiewicz, 2008. Preliminary study on the occurrence of *Toxoplasma gondii* in *Ixodes ricinus* ticks from north-western Poland with the use of PCR. Ann. Agric. Environ. Med., 15: 333-338.
- Sroka, J., J. Chmielewska-Badora and J. Dutkiewicz, 2002. Ixodes ricinus as a potential vector of Toxoplasma gondii. Ann. Agric. Environ. Med., 10: 121-123.
- Sroka, J., J. Szymanska and A. Wojcik-Fatla, 2009. The occurrence of *Toxoplasma gondii* and *Borrelia burgdorferi* sensu lato in *Ixodes ricinus* ticks from east Poland with the use of PCR. Ann. Agric. Environ. Med., 16: 313-319.
- Szabo, M.P.J. and G.H. Bechara, 1997. Immunisation of dogs and guinea pigs against *Rhipicephalus sanguineus* ticks using gut extract. Vet. Parasitol., 68: 283-294.
- Woke, P.A., L. Jacobs, F.E. Jones and M.L. Melton, 1953. Experimental results on possible arthropod transmission of toxoplasmosis. J. Parasitol., 39: 523-532.